Imaging approaches with advanced prostate cancer: techniques and timing

David Leung, MD, Saravanan Krishnamoorthy, MD, Lawrence Schwartz, MD, Chaitanya Divgi, MD

Department of Radiology, Columbia University Medical Center, New York, New York, USA

LEUNG D, KRISHNAMOORTHY S, SCHWARTZ L, DIVGI C. Imaging approaches with advanced prostate cancer: techniques and timing. *Can J Urol* 2014;21(Suppl 1):42-47.

Introduction: In conjunction with biomarkers, imaging is an important component of the diagnostic work up and subsequent management of men with prostate cancer. **Materials and methods:** The relevant literature was retrieved from a search of MEDLINE with appropriate

key words. **Results:** Osseous metastases develop in close to 90% of patients with metastatic prostate cancer, thus making bone scans (single photon, using Tc-99m labeled phosphonates) the mainstay of imaging in advanced prostate cancer. Bone scans are limited by their lack of specificity and an unclear relationship between bone scan changes and disease progression or response to therapy.

Introduction

The focus of this review is imaging in advanced prostate cancer. Imaging to identify cancer in the intact prostate gland is not currently a part of standard of care, and is achieved usually by magnetic resonance imaging (MRI).

Address correspondence to Dr. Chaitanya Divgi, Department of Radiology, Columbia University Medical Center, 722 West 168th Street, New York, NY 10032 USA In addition to Tc-99m bone scans, other technologies that accurately identify of sites of active disease would considerably aid castration resistant prostate cancer (CRPC) management. Accordingly, metabolic imaging, cell surface receptor targeting, and magnetic resonance imaging (MRI) are being studied for their role in evaluating metastatic disease. Due to the increasing availability of advanced imaging modalities, the optimal modality and appropriate clinical time point for its use remains unclear.

Conclusion: A number of imaging modalities are currently or imminently available for use in advanced prostate cancer. Future research will focus on the appropriate incorporation of these modalities in prostate cancer management.

Key Words: castration resistant prostate cancer, CRPC, molecular imaging, FDG, NaF, PET, MRI, androgen receptors

Rising PSA after definitive primary therapy

Typically, after definitive surgical or radiation therapy for primary prostate cancer, patients are followed with serial prostate-specific antigen (PSA). A rapidly rising PSA has been found to portend a poor prognosis,² and the PSA doubling time has been found to be predictive of positive imaging studies, typically bone scans.³

Bone scans, most frequently carried out using single photon scintigraphic imaging of a bone-seeking radiopharmaceutical –technetium-99m linked to a

	Bone scan with Tc-99m phosphonate	Bone PET scan with F-18 sodium fluoride (NaF)
Radionuclide	Tc-99m	Fluorine-18
Half-life	6 hours	2 hours
Radiation dose	5 milli Sievert	2.5 milli Sievert
Time for scan	Typically 30 minutes, starting 2-3 hours after injection	Typically 15 minutes, starting 30 minutes after injection
Cost	Approved imaging study	Carried out under NOPR, for Medicare patients; costs variable, typically more expensive than single photon bone scan
Accuracy	High	More sensitive and specific

TABLE 1. Main differences between two imaging modalities

suitable phosphonate (MDP most commonly) – remain the mainstay of imaging metastatic prostate cancer. Bone scans are typically carried out to identify metastatic disease. Bone is the site of metastases in 90% of patients with metastatic prostate cancer.⁴ The Bone Scan Index, an estimate of metastatic bone,⁵ is a metric that has shown promise as a pharmacodynamic biomarker⁶ and these measurements have been automated with some success,⁷ though the overall technique remains rather cumbersome to use. Sodium fluoride-18 ([18F]NaF) PET, Figure 1, is generally considered more sensitive than

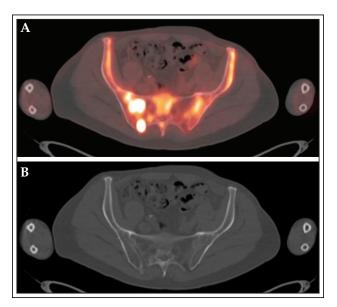

Figure 1. Bone PET with fluorine-18 (F-18) sodium fluoride in a patient with CRPC. The lesions seen on the PET/CT are not always evident on the CT alone. **A.** Fused PET/CT. **B.** CT bone window.

bone scintigraphy, though comprehensive prospective comparisons are lacking and are now being addressed in a National Oncologic PET Registry (NOPR) trial.⁸ Several small studies have demonstrated the greater accuracy of NaF PET in the detection of bone metastases.^{9,10} In particular, NaF has a higher specificity than conventional bone scintigraphy, leading to its higher accuracy. Table 1 illustrates the main differences between these two imaging modalities.

Computed tomography (CT) is carried out to assess extra-osseous tumor involvement, though bone lesions may also be identified as blastic or mixed lesions. Soft tissue disease is usually nodal, identified using CT scans, and does not contribute much to disease morbidity.¹¹

Identification of disease outside the prostate bed by one or more of the imaging modalities described above leads to systemic therapy. Such therapy is followed with serial bone scans, though these are useful primarily to identify progression of disease. The frequency with which bone scans are carried out is highly variable, based on reimbursement as well as on patient characteristics – elderly patients with underlying bone and joint disease may have confounding results, limiting the utility of the bone scans; usually, bone scans are carried out only when PSA changes are such that treating physicians need objective evidence of osseous metastases.

Imaging of castration resistant prostate cancer

Metabolic imaging

The mainstay of imaging prostate cancer remains the bone scan, either using scintigraphy or PET/CT. However, several molecular agents are being studied, particularly with PET/CT.

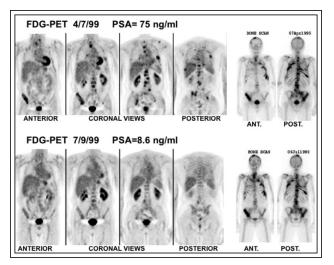

Figure 2. FDG PET and bone scans in a patient with CRPC receiving chemotherapy. Upper panel, baseline images. Lower panel, after 4 cycles of taxane therapy. Note that the lesions seen on FDG PET at baseline have largely disappeared, while conventional bone scintigraphy appears unchanged.

Metabolic imaging with fluorine-18 fludeoxyglucose (FDG) has been studied in prostate cancer, and has been demonstrated to target metastases, particularly in castration resistant prostate cancer (CRPC).¹² Moreover, at least one study has demonstrated that improvement on FDG PET/CT being concordant with PSA decreases.¹³ FDG-avid cancers are probably more likely to be castration resistant, and thus FDG may be useful both for the identification of a castration resistant phenotype as well as a pharmacodynamic biomarker, Figure 2.

PET/CT with radiolabeled choline has been found to be extremely useful in the identification of prostate cancer,14-16 in the treatment-naïve as well as the castration resistant patient, with no evidence currently of differential phenotype-specific metabolism. Choline is essential to the production of phosphotidyl choline necessary for cell membrane integrity; cancer cell membranes have elevated phosphatidyl choline levels, resulting in increased amounts of exogenous (and perhaps endogenous, detected by MRI) amounts of trapped choline in tumor cell membranes.¹⁴ Initial studies were carried out with carbon-11 labeled choline. An Italian study¹⁵ found that while radiolabeled choline was useful in identification of bone metastases, conventional bone scintigraphy had higher overall accuracy; positron-labeled choline PET/ CT therefore is no substitute for bone scintigraphy at this time. The U.S. Food and Drug Administration

(FDA) recently approved a New Drug Application filed by the Mayo Clinic for the production and use of 11 C-choline for PET imaging.¹⁶ It is expected that the agent will have high accuracy in identification of recurrent disease after primary definitive therapy.

The 20-minute half-life of carbon-11 precludes centralized production and distribution of the radiopharmaceutical. Fluorine-18 is a positron-emitting nuclide used for PET, primarily because of its favorable imaging characteristics and its nearly 2-hour half-life. Fluorocholine has therefore been studied by numerous groups and has been shown to have utility in the detection of recurrent/metastatic prostate cancer.¹⁷ Fluorocholine has been shown to have better accuracy than NaF bone PET in identification of bone metastases in CRPC.¹⁸

Another metabolic agent that has been studied in prostate cancer has been radiolabeled acetate, a fatty acid. Most studies have reported the use of carbon-11 labeled acetate, ^{19,20} and also shown that [11C]-acetate may have better accuracy both in detection as well as in response determination of prostate cancer metastases.²¹⁻²³

A recent review²⁴ provides a comprehensive overview of the utilization of these tracers in prostate cancer, and highlights their characteristics.

Imaging of cell surface receptors

Most prostate cancers are abundant in androgen receptors (AR) at the outset. These receptors may therefore be imaged using a positron-labeled androgen.²⁵ These promising early results by Katzenellenbogen et al led to the clinical exploration of [18F]-labeled dihydroxytestosterone, or FDHT, in the assessment of AR expression in CRPC.^{26,27} These studies have not been developed systematically to assess the utility of this novel hormone receptor imaging agent in CRPC, they have served to illustrate the continuum between AR expression and loss, and its relationship to the "castration resistant" state, in the progression of this disease.

Another receptor that is being increasingly studied in prostate cancer is the prostate specific membrane antigen (PSMA). This transmembrane receptor was first imaged with a single photon emitter, indium-111 linked via a chelate (pendetide) to a murine monoclonal antibody, capromab. Indium-111 labeled capromab pendetide was approved by the FDA for the identification of recurrent prostate cancer after primary definitive therapy.²⁸ However, its relatively low accuracy has restricted its use to those instances where MR is equivocal for prostate bed recurrence, and imaging with this agent is fraught with technical challenges; it is consequently not utilized in most centers.²⁹ It is generally believed that its low accuracy is due partly to the antibody targeting an intracellular domain of the PSMA molecule.³⁰

Bander et al developed an antibody, J591, that targets the extracellular domain, and this antibody, while developed initially as a therapeutic, has shown promise as an imaging agent.³¹ PSMA has several advantages as a target, since its over-expression is directly proportional to the de-differentiation of the prostate cell – it is thus expressed in greater quantities on the castration resistant than in the -sensitive cancer cell.³² While initial imaging studies were carried out with indium-111, with the inherent limitations of single photon scintigraphy, recent reports have suggested that accuracy of detection may improve with PET using zirconium-89 labeled anti-PSMA antibody.³³

Small molecules that target PSMA are also being evaluated. They have shown utility in detection, and an advantage compared to the macromolecular antibody is that clearance is rapid and thus imaging can be carried out the same day with more widely available positron emitters.^{34,35}

Magnetic resonance imaging (MRI)

The lack of widespread utilization of whole body MRI has limited the number of studies that have evaluated the role of this imaging modality in CRPC, Figure 3. More frequent has been assessment of individual lesions, using functional parameters obtained by advanced MRI techniques including dynamic contrast enhanced or DCE MRI, and diffusion-weighted or DW-MRI. Both may have a role as pharmacodynamic biomarkers.

Bone metastases have been evaluated using both these methods.³⁶ DCE MRI has been used to identify marrow

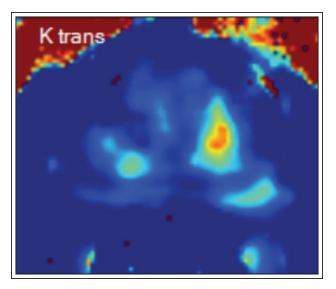

Figure 3. Parametric image of K_{trans} , a measure of vascularity in a prostate. The red area represents a high Gleason prostate cancer.

infiltration by prostate cancer; the abnormal marrow has higher values of a semi-quantitative parameter that measures flow.³⁷ Diffusion weighted imaging has been used both to characterize metastases³⁸⁻⁴⁰ and as a predictive⁴¹ and pharmacodynamic^{42,43} biomarker.

Hyperpolarized nuclei have properties that permit MRI with extremely high sensitivity, and carbon-13 is a hyperpolarized nucleus that has been successfully studied in humans labeled to pyruvate. Hyperpolarized C-13 labeled pyruvate has shown promising results in imaging prostate cancer,⁴⁴ and studies are underway to address its utility.

Timing

When should imaging be carried out? The only consensus document for CRPC in this regard is unclear.⁴⁵ Bone scans should be repeated preferably only after the end of a course of therapy. A bone scan that shows progression may represent a flare response, and thus unless there are multiple new lesions (usually two or more) that persist in a follow up scan obtained at least 6 weeks later, the scan cannot be considered to be progression. Bone scans moreover rarely demonstrate a reduction in uptake intensity or lesion number following successful therapy, and hence cannot be used to reliably document response.

Metabolic and receptor imaging, particularly with PET and MRI, may have an important role in assessment of therapy response. These techniques have been shown to be extremely promising, but there are few studies that have systematically evaluated these novel methods, and the cost constraints of most modern imaging techniques preclude their widespread utilization especially given the low cost of currently available biomarkers for estimation of extent of disease.

Biochemical change is however not rapid. The ultimate value of the novel imaging biomarkers may therefore be not in their utility as pharmacodynamic biomarkers, but as predictive or prognostic of aggressive disease, or indeed as EARLY pharmacodynamic biomarkers. This last may be particularly useful as costly and unnecessary therapy may well be avoided by an early indication of the futility of a particular therapy.

Conclusion

Imaging castration resistant prostate cancer is still in its infancy. In particular, bone metastases remain nonmeasurable, evaluated by bone scans that are sensitive but not specific. Novel imaging techniques that assess extent of disease in the whole body are limited to molecular imaging, particularly PET/CT. MRI can carry out assessment of individual lesions, with predictive and pharmacodynamic potential. The development of an accurate imaging biomarker is fraught with difficulties, both economic and logistic. There is increasing necessity, however, for the development of imaging tools that can characterize the cancer phenotype, since imaging permits assessment of lesions throughout the body. Proper application and development of the range of available imaging modalities and techniques will lead to more rapid identification and appropriate modification of targeted therapies in this prevalent disease with a grim prognosis.

Disclosure

Dr. David Leung, Saravanan Krishnamoothy and Lawrence Schwartz have no potential conflict of interest. Dr. Chaitanya Divgi has received honoraria from Bayer AG and Wilex AG.

References

- 1. Moore CM, Robertson NL, Arsanious N et al. Image-guided prostate biopsy using magnetic resonance imaging-derived targets: a systematic review. *Eur Urol* 2013;63(1):125-140.
- D'Amico ÁV, Moul J, Carroll PR, Sun L, Lubeck D, Chen MH. Prostate specific antigen doubling time as a surrogate end point for prostate cancer specific mortality following radical prostatectomy or radiation therapy. J Urol 2004;172(5 Pt 2): S42-S46.
- Perlmutter MA, Lepor H. Prostate-specific antigen doubling time is a reliable predictor of imageable metastases in men with biochemical recurrence after radical retropubic prostatectomy. Urology 2008;71(3):501-505.
- Bubendorf L, Schopfer A, Wagner U et al. Metastatic patterns of prostate cancer: an autopsy study of 1589 patients. *Hum Pathol* 2000;31(6):578-583.
- Imbriaco M, Larson SM, Yeung HW et al. A new parameter for measuring metastatic bone involvement by prostate cancer: the bone scan index. *Clin Cancer Res* 1998;4(7):1765-1772.
- 6. Dennis ER, Jia X, Mezheritskiy IS et al. Bone scan index: a quantitative treatment response biomarker for castrationresistant metastatic prostate cancer. *J Clin Oncol* 2012;30(5): 519-524.
- 7. Ulmert D, Kaboteh R, Fox JJ et al. A novel automated platform for quantifying the extent of skeletal tumour involvement in prostate cancer patients using the bone scan index. *Eur Urol* 2012; 62:78-84.
- National Oncologic Pet Registry. Available from URL: http:// www.cancerpetregistry.org/. Accessed December 29, 2013.
- Even-Sapir E, Metser U, Mishani E et al. The detection of bone metastases in patients with high-risk prostate cancer: 99mtcmdp planar bone scintigraphy, single- and multifield-of-view SPECT, 18F-fluoride pet, and 18F-fluoride PET/CT. J Nucl Med 2006;47(2):287–297.

- 10. Iagaru A, Mittra E, Dick DW, Gambhir SS. Prospective evaluation of (99m)Tc MDP scintigraphy, (18)f NaF PET/CT, and (18)FDG PET/CT for detection of skeletal metastases. *Mol Imaging Biol* 2012;14(2):252-259.
- 11. Scher HI, Morris MJ, Kelly WK et al. Prostate cancer clinical trial end points: "RECIST"ing a step backwards. *Clin Cancer Res* 2005;11(14):5223-5232.
- 12. Schöder H, Herrmann K, Gönen M et al. 2-[18F]fluoro-2deoxyglucose positron emission tomography for the detection of disease in patients with prostate-specific antigen relapse after radical prostatectomy. *Clin Cancer Res* 2005;11(13):4761-4769.
- 13. Morris MJ, Akhurst T, Larson SM et al. Fluorodeoxyglucose positron emission tomography as an outcome measure for castrate metastatic prostate cancer treated with antimicrotubule chemotherapy. *Clin Cancer Res* 2005;11(9):3210-3216.
- Tolvanen T, Yli-Kerttula T, Ujula T et al. Biodistribution and radiation dosimetry of [(11)C]choline: a comparison between rat and human data. *Eur J Nucl Med Mol Imaging* 2010;37(5):874-883.
- 15. Picchio M, Spinapolice EG, Fallanca F et al. [11C]choline PET/CT detection of bone metastases in patients with PSA progression after primary treatment for prostate cancer: comparison with bone scintigraphy. *Eur J Nucl Med Mol Imaging* 2012;39(1):13-26.
- 16.U.S. Food and Drug Administration (FDA). Available from URL: http://www.fda.gov/NewsEvents/Newsroom/ PressAnnouncements/ucm319201.htm?source=govdelivery. Accessed December 29, 2013.
- 17. Bauman G, Belhocine T, Kovacs M, Ward A, Beheshti M, Rachinsky I. 18F-fluorocholine for prostate cancer imaging: a systematic review of the literature. *Prostate Cancer Prostatic Dis* 2012;15(1):45-55.
- 18. Beheshti M, Vali R, Waldenberger P et al. Detection of bone metastases in patients with prostate cancer by 18F fluorocholine and 18F fluoride PET-CT: a comparative study. *Eur J Nucl Med Mol Imaging* 2008;35(10):1766-1774.
- 19. Oyama N, Akino H, Kanamaru H et al. 11c-acetate pet imaging of prostate cancer. J Nucl Med 2002;43(2):181-186.
- 20. Oyama N, Miller TR, Dehdashti F et al. 11C-acetate pet imaging of prostate cancer: detection of recurrent disease at PSA relapse. *J Nucl Med* 2003;44(4):549–555.
- 21. Fricke E, Machtens S, Hofmann M et al. Positron emission tomography with 11C-acetate and 18F-FDG in prostate cancer patients. *Eur J Nucl Med Mol Imaging* 2003;30(4):607-611.
- 22. Yu EY, Muzi M, Hackenbracht JA et al. C11-acetate and F-18 FDG PET for men with prostate cancer bone metastases: relative findings and response to therapy. *Clin Nucl Med* 2011; 36(3):192-198.
- Matthies A, Ezziddin S, Ulrich EM et al. Imaging of prostate cancer metastases with 18f-fluoroacetate using pet/ct. *Eur J Nucl Med Mol Imaging* 2004;31(5):797.
- 24. Jadvar H. Prostate cancer: PET with 18F-FDG, 18F- or 11C-acetate, and 18F- or 11C-choline. J Nucl Med 2011;52(1):81-89.
- 25. Brandes SJ, Katzenellenbogen JA. Fundamental considerations in the design of fluorine-18 labeled progestins and androgens as imaging agents for receptor-positive tumors of the breast and prostate. *Int J Rad Appl Instrum B* 1988;15(1):53-67.
- 26. Larson SM, Morris M, Gunther I et al. Tumor localization of 16beta-18F-fluoro-5-alpha-dihydrotestosterone versus 18F-FDG in patients with progressive, metastatic prostate cancer. J Nucl Med 2004;45(3):366-373.
- 27. Dehdashti F, Picus J, Michalski JM et al. Positron tomographic assessment of androgen receptors in prostatic carcinoma. *Eur J Nucl Med Mol Imaging* 2005;32(3):344-350.
- Manyak MJ. Indium-111 capromab pendetide in the management of recurrent prostate cancer. *Expert Rev Anticancer Ther* 2008;8(2): 175-181.
- 29. Pucar D, Sella T, Schöder H. The role of imaging in the detection of prostate cancer local recurrence after radiation therapy and surgery. *Curr Opin Urol* 2008;18(1):87-97.

- 30. Bander NH. Technology insight: monoclonal antibody imaging of prostate cancer. *Nat Clin Pract Urol* 2006;3(4):216-225.
- 31. Pandit-Taskar N, O'Donoghue JA, Morris MJ et al. Antibody mass escalation study in patients with castration-resistant prostate cancer using 1111n-J591: lesion detectability and dosimetric projections for 90Y radioimmunotherapy. *J Nucl Med* 2008;49(7):1066-1074.
- 32. Osborne JR, Akhtar NH, Vallabhajosula S, Anand A, Deh K, Tagawa ST. Prostate-specific membrane antigen-based imaging. *Urol Oncol* 2013;31(2):144-154.
- 33. Evans MJ, Smith-Jones PM, Wongvipat J et al. Noninvasive measurement of androgen receptor signaling with a positronemitting radiopharmaceutical that targets prostate-specific membrane antigen. *Proc Natl Acad Sci U S A* 2011;108(23):9578-9582.
- 34. Afshar-Oromieh A, Haberkorn U, Hadaschik B et al. PET/MRI with a (68)Ga-PSMA ligand for the detection of prostate cancer. *Eur J Nucl Med Mol Imaging* 2013;40(10):1629-1630.
- 35. Afshar-Oromieh A, Zechmann CM, Malcher A et al. Comparison of PET imaging with a (68)Ga-labelled PSMA ligand and (18) F-choline-based PET/CT for the diagnosis of recurrent prostate cancer. *Eur J Nucl Med Mol Imaging* 2014;41(1):11-20.
- 36. Barrett T, Gill AB, Kataoka MY et al. DCE and DW MRI in monitoring response to androgen deprivation therapy in patients with prostate cancer: a feasibility study. *Magn Reson Med* 2012;67(3):778-785.
- Michoux N, Simoni P, Tombal B et al. Evaluation of DCE-MRI post-processing techniques to assess metastatic bone marrow in patients with prostate cancer. *Clin Imaging* 2012;36(4):308-315.
- 38. Luboldt W, Kufer R, Blumstein N et al. Prostate carcinoma: diffusion weighted imaging as potential alternative to conventional MR and 11C-choline PET/CT for detection of bone metastases. *Radiology* 2008;249(3):1017-1025.
- 39. Nakanishi K, Kobayashi M, Nakaguchi K et al. Whole-body MRI for detecting metastatic bone tumor: diagnostic value of diffusionweighted images. *Magn Reson Med Sci* 2007;6(3):147-155.
- 40. Lecouvet FE, El Mouedden J, Collette L et al. Can whole-body magnetic resonance imaging with diffusion-weighted imaging replace Tc-99m bone scanning and computed tomography for single-step detection of metastases in patients with high-risk prostate cancer? *Eur Urol* 2012;62(1):68-75.
- 41. Lee KC, Bradley DA, Hussain M et al. A feasibility study evaluating the functional diffusion map as a predictive imaging biomarker for detection of treatment response in a patient with metastatic prostate cancer to the bone. *Neoplasia* 2007;9(12):1003-1011.
- 42. Reischauer C, Froehlich JM, Koh DM et al. Bone metastases from prostate cancer: assessing treatment response by using diffusion-weighted imaging and functional diffusion maps: initial observations. *Radiology* 2010;257(2):523-531.
- 43. Messiou C, Collins DJ, Giles S et al. Assessing response in bone metastases in prostate cancer with diffusion weighted MRI. *Eur Radiol* 2011;21(10):2169-2177.
- 44. Nelson SJ, Kurhanewicz J, Vigneron DB et al. Metabolic imaging of patients with prostate cancer using hyperpolarized [1-13C] pyruvate. *Sci Transl Med* 2013;5(198):198ra108.
- 45. Scher HI, Halabi S, Tannock I et al. Prostate Cancer Clinical Trials Working Group. Design and end points of clinical trials for patients with progressive prostate cancer and castrate levels of testosterone: recommendations of the Prostate Cancer Clinical Trials Working Group. *J Clin Oncol* 2008;26(7):1148-1159.